

Retinoblastoma protein expression in nasopharyngeal carcinoma

Navapun Charuruks*

Shanop Shuangshoti, JR** Apiwat Mutirangura****

Pakpoom Supiyaphun**** Narin Voravud*****

Charuruks N, Shuangshoti S JR, Mutirangura A, Supiyaphun P, Voravud N. Retinoblastoma protein expression in nasopharyngeal carcinoma. Chula Med J 2000 Feb; 44(2): 107 - 17

- Background** : *Alterations in the retinoblastoma (RB) gene and its protein products have been detected in numerous solid tumor malignancies. Loss of RB function is believed to contribute to neoplastic transformation.*
- Objective** : *To study the alteration of pRB in nasopharyngeal carcinomas (NPC), we designed to determined pRB status by immunohistochemical analysis in paraffin-embedded tissue sections.*
- Materials and methods** : *Since a variety of RB gene mutations have been described which cause absence or alterations of pRB expression, thirty - eight formalin fixed, paraffin-embedded tissue sections were examined for the pRB expression, and the results correlated to the patients' characteristics.*
- Results** : *There was alteration of pRB expression in 16 of the 38 (42.1%) tissue sections. Although there was no statistically significance ($p < 0.05$) between the expression alteration and the patients' characteristics, our data demonstrated that the defective expression*

* Department of Laboratory Medicine, Faculty of Medicine, Chulalongkorn University

** Department of Pathology, Faculty of Medicine, Chulalongkorn University

*** Department of Anatomy, Faculty of Medicine, Chulalongkorn University

**** Department of Otolaryngology, Faculty of Medicine, Chulalongkorn University

*****Department of Medicine, Faculty of Medicine, Chulalongkorn University

in 3 of 12 (25%) in the low stage (I and II) and the higher defect was found in 13 of 26 (50%) in the high stage (III and IV).

Conclusions : *Our data not only showed the early pRB alteration but also the important role in NPC multistage tumorigenesis. Further study to determine of the pathogenesis of Epstein-Barr virus (EBV) in NPC should provide an important explanation for NPC tumorigenesis.*

Key words : *Retinoblastoma expression, Nasopharyngeal carcinoma.*

Reprint request : Charuruks N, Department of Laboratory Medicine, Faculty of Medicine,
Chulalongkorn University, Bangkok 10330, Thailand.

Received for publication. November 10, 1999.

นพวรรณ จารุรักษ์, ชนพ ช่างโชติ, อภิวัฒน์ มุทิตางกูร, ภาคภูมิ สุปัยพันธุ์, นรินทร์ วรวุฒิ.
การตรวจพบโปรตีนเรติโนบลาสโตมาในโรคมะเร็งโพรงหลังจมูก. จุฬาลงกรณ์เวชสาร 2543 ก.พ;
44(2): 107 - 17

- ปัญหาของการทำวิจัย** : มีรายงานความผิดปกติของยีนและโปรตีน RB ในโรคมะเร็งหลายชนิด เชื่อว่าการสูญเสียการทำงานของยีน RB มีความสำคัญต่อการเกิดเป็นโรคมะเร็ง
- วัตถุประสงค์** : เพื่อศึกษาหาความผิดปกติของโปรตีน RB ในโรคมะเร็งโพรงหลังจมูก คณะผู้วิจัยทำการตรวจหาโปรตีน RB โดยวิธี immunohistochemistry ในชิ้นเนื้อพาราฟิน
- วัสดุและวิธีการวิจัย** : เนื่องจากมีรายงานว่าเกิดการกลายพันธุ์ของยีน RB ทำให้เกิดความผิดปกติในการตรวจพบโปรตีน RB คณะผู้วิจัยจึงทำการย้อนหาโปรตีน RB ในชิ้นเนื้อพาราฟิน 38 ราย และทำการศึกษาหาความสัมพันธ์กับคุณสมบัติของผู้ป่วย
- ผลการวิจัย** : พบว่ามีความผิดปกติของการตรวจพบโปรตีน RB 16 ราย ใน 38 ราย (คิดเป็นร้อยละ 42.1) แม้จะไม่พบความแตกต่างอย่างมีนัยสำคัญทางสถิติ ($p < 0.05$) ระหว่างการตรวจพบโปรตีน RB และความสัมพันธ์กับคุณสมบัติของผู้ป่วย แต่ข้อมูลของคณะผู้วิจัยได้แสดงให้เห็นว่ามีความผิดปกติของการตรวจพบโปรตีน RB 3 ราย ใน 12 ราย (คิดเป็นร้อยละ 25) ในกลุ่มระยะต้น ๆ (I และ II) และพบความผิดปกติของการย้อนพบโปรตีน RB 13 ราย ใน 26 ราย (คิดเป็นร้อยละ 50) ในกลุ่มระยะรุนแรง (III และ IV)
- สรุป** : ข้อมูลของคณะผู้วิจัยได้แสดงให้เห็นว่าไม่เพียงแต่จะพบว่ามี ความผิดปกติของการตรวจพบโปรตีน RB ในระยะต้นเท่านั้น แต่พบว่าการตรวจพบโปรตีน RB มีความสำคัญต่อระยะต่าง ๆ ของโรคมะเร็งโพรงหลังจมูก การศึกษาหาพยาธิกำเนิดจากการติดเชื้อไวรัส Epstein-Barr ของโรคมะเร็งดังกล่าวเป็นสิ่งที่จะต้องศึกษาต่อไป

Nasopharyngeal carcinoma (NPC) is one of the most common cancers in southern China and Southeast Asia.⁽¹⁻²⁾ It is unique among cancers of the head and neck in that it affects young patients, frequently has an undifferentiated histological appearance, and is associated with Epstein-Barr virus (EBV) infection.⁽³⁾ Several genetic alterations in NPC pathogenesis involve multiple genetic changes associated with the activation of oncogenes and the inactivation of tumor suppressor genes.⁽⁴⁻⁵⁾

The retinoblastoma gene (*RB*) was originally identified as the tumor suppressor gene involved in hereditary retinoblastoma.⁽⁶⁾ It encodes a 110 to 116 kDa nuclear protein known as the retinoblastoma protein (pRB).⁽⁷⁾ The pRB acts as a transcriptional regulator of genes involved in DNA synthesis and cell-cycle control.⁽⁸⁾ The *RB* gene is mutated or otherwise inactivated in a wide array of human tumors, which in turn results in absent or defective pRB expression.⁽⁹⁻¹⁰⁾ Several studies which have identified allele loss in the vicinity of the *RB* gene in head and neck cancer,⁽¹¹⁾ but this loss was not necessarily associated with absence of the pRB.⁽¹²⁻¹³⁾ A few studies have showed that there are no *RB* gene alterations in NPC,⁽¹⁴⁾ but little is known about pRB expression in this cancer.

To evaluate the presence or absence of the protein product in tumor cells, our study conducted immunohistochemistry assays for pRB. Immunostaining is advantageous in its ability to demonstrate the absence of the protein regardless of the mechanism for that absence. Specifically, homozygous deletion, and hemizygous deletion accompanied by mutation of the remaining allele, usually results in no protein production. In this study, the pRB expression was examined in formalin-fixed, paraffin-embedded tissue

sections of 38 NPC cases. Results were interpreted in relationship to tumor histology, staging, and patients' sex and age.

Materials and Methods

Tumor specimens:

Thirty-eight formalin fixed, paraffin-embedded nasopharyngeal cancer specimens were obtained from the Department of Pathology, Faculty of Medicine, Chulalongkorn University. All tumors were examined by one pathologist to determine histological differentiation of tissues according to WHO classification. All cases were determined for TMN stage according to the American Joint Committee for Cancer Staging and End Results Reporting (AJCC). All patients' data were reviewed and characteristics are shown in Table 1.

Immunohistochemistry:

RB immunostains were performed on formalin fixed, paraffin-embedded tissue sections using purified mouse anti-human pRB monoclonal antibody (Mab) clone PMG G3-245 which was obtained from PharMingen (San Diego, CA). As a detection system the Vector (Burlingame, A) ABC Elite kit was used. The antigen retrieval method was modified from a procedure described by Shi et al.⁽¹⁵⁾ After methanol hydrogen peroxide blocking, slides were washed in distilled water and immersed in a Coplin jar filled with Tris-HCl : 0.01 M acetate buffer (pH 1). They were then incubated at 100°C in a microwave oven for 5 min x 4 times. After heating, they were transferred immediately to a distilled water rinse followed by 2 phosphate buffer saline (PBS) (pH 7.6) washes. For immunohistochemical analysis, the PMG G3-245 Mab were used at concentrations of 1.0 mg/mL. Incubation time was 2 hours at room temperature, followed by Vector ABC

Table 1. Patients' characteristics.

Characteristics	Total	Male	Female
1. Number	38	27	11
2. Age (year)	51.9 (20 - 72)	53.6 (20 - 72)	47.7 (21 - 70)
3. WHO Classification			
Type I - Keratinizing squamous cell carcinoma	-	-	-
Type II - Non - keratinizing carcinoma	16	11	5
Type III - Undifferentiated carcinoma	22	16	6
4. TNM stage			
Stage I	3	3	-
Stage II	9	7	2
Stage III	11	6	5
Stage IV	15	11	4

Elite kit protocol. Counter stain was performed by using methyl green.

Interpretation:

The pRB expression in a tissue section of a neoplasm was considered normal if definite nuclear staining could be identified in all areas of the tumor. Frequently, staining intensity was not uniform, and not all nuclei, either normal or neoplastic, were stained. The pRB expression in a tumor was considered aberrant if either the whole section or major focal areas within the section showed no nuclear staining in neoplastic cells and if definite nuclear staining was seen in immediately adjacent non-neoplastic cells. Cytoplasmic staining, which was noted in some specimens, was disregarded. The pRB expression was assessed by estimating the staining of nucleus, and the maximum staining intensity was graded as -(absent), +/- (very weak), +

(weak but distinct), 2+(moderate) or 3+(strong) (Figure 1.). Distinct nuclear immunostaining was interpreted as a positive (+, 2+, and 3+) staining result for pRB.⁽¹⁶⁾

Statistical Analysis:

Statistical significance among categorical data was evaluated using the Chi-square (χ^2) test, and confidence level as percentage and $p < 0.05$ was considered statistically significant.

Results

Thirty-eight cases of NPC were evaluated for pRB expression by the an immunohistochemical method using the PMG G3-245 Mab. Among these 38 cases, 27 were males with an average age of 53.6 year old and 11 were females with an average age of 47.7 year old. Sixteen cases were classified as WHO

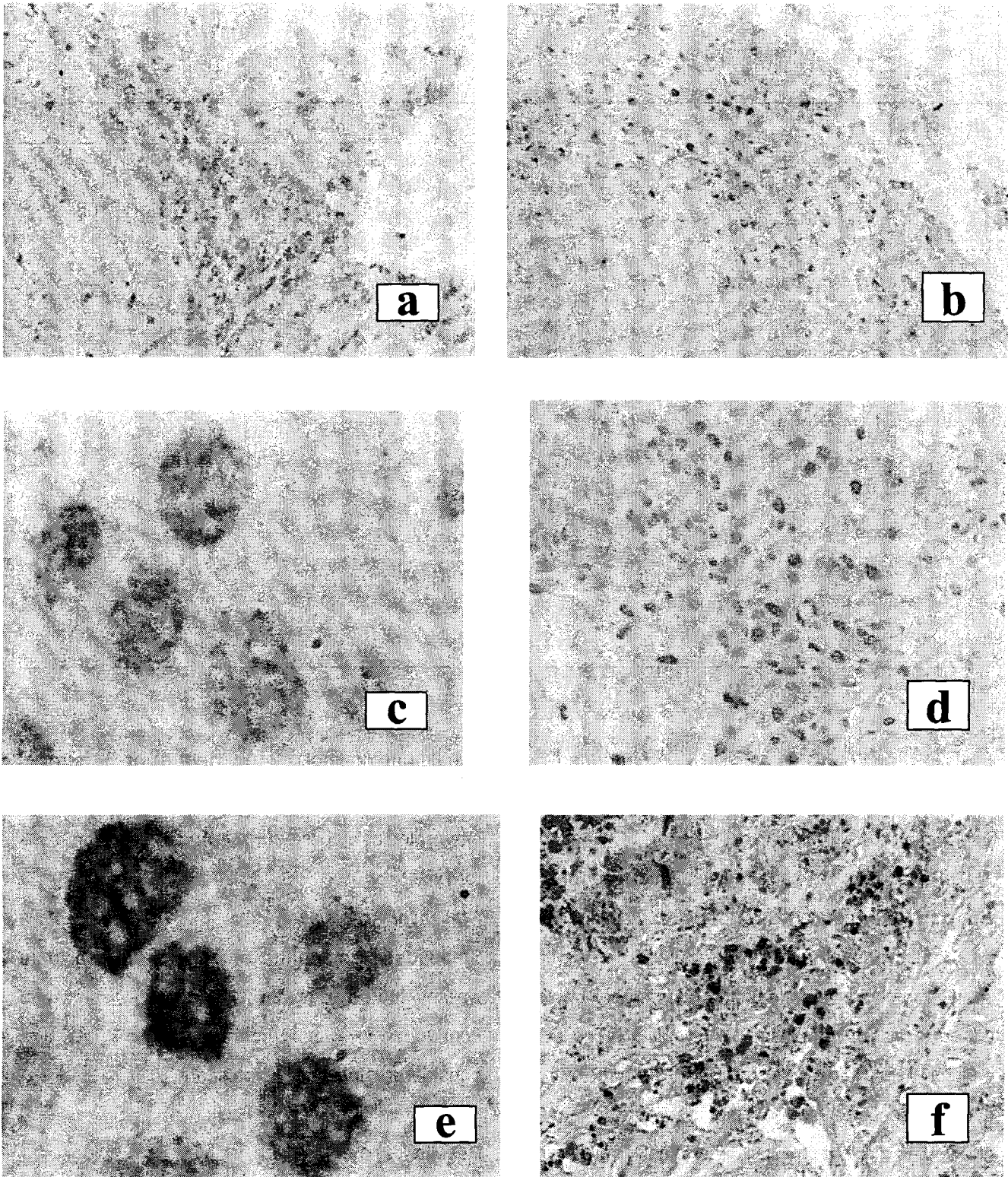

Figure 1. Immunohistochemical staining of NPC using PMG3-245 Mab.

a). Tumor with very weak (+/-) pRB staining (magnification x 100). b). and c). NPC tissues showing weak (+) pRB expression (x 100) and oil magnification (x 1000) in respectively. Moderate (2+) pRB expression at low (x 100) and oli power (x 1000) in d). and e). in respectively. f). Tumor with strong (3+) pRB staining (x 100).

type II, and 22 cases were WHO type III. Three, 9, 11 and 15 cases were graded as TMN stage I, II, III and IV, respectively. The pRB expression was detectable in 22 of the 38 (57.9%) cases. According to our data (Table 2), there was no statistically significant difference ($p > 0.05$) of the pRB expression between sex [male: pRB positive was 15 of 27 (55.6) cases; female: pRB positive was 7 of 11 (63.6%) cases], age [≤ 40 year old: pRB positive was 7 of 10 (70%) cases; > 40 year old: pRB positive was 15 of 28 (53.6%) cases], WHO classification [type II: pRB positive was 9 of 16 (56.2%) cases; type III: pRB positive was 13 of 22 (59.1%) cases], and TMN stage

[stage I-II, low stage group, pRB positive was 9 of 12 (75%) cases; stage III-IV, high stage group, pRB positive was 13 of 26 (50%) cases]. However, from the data, the alteration of pRB expression was an early event in NPC, since the defective pRB expression was found in 3 of 12 (25%) cases during stages I-II and the abnormal pRB expression was demonstrated higher level in 13 of 26 (50%) cases regarded to the high stage (stage III and IV) cancer (Figure 2.). In addition, the total alteration of the pRB expression was 16 of 38 (42.1%) cases. This data suggests the possible important role in the development of NPC.

Table 2. The pRB expression in NPC (n=38).

Chracteristics	pRB expression		P - value
	negative	positive	
1. Total (n = 38)	16 (42.1%)	22 (57.9%)	
2. Sex : Male (n = 27)	12 (44.4%)	15 (55.6%)	} P > 0.05
Female (n = 11)	4 (36.4%)	7 (63.6%)	
3. Age (year) :			
≤ 40 year old (n = 10)	3 (30%)	7 (70%)	} P > 0.05
> 40 year old (n = 28)	13 (46.4%)	15 (53.6%)	
4. WHO classification			
Type II (n = 16)	7 (43.8%)	9 (56.2%)	} P > 0.05
Type III (n = 22)	9 (40.9%)	13 (59.1%)	
5. TNM stage			
Stage I - II (n = 12)	3 (25%)	9 (75%)	} P > 0.05
Stage III - IV (n = 26)	13 (50%)	13 (50%)	

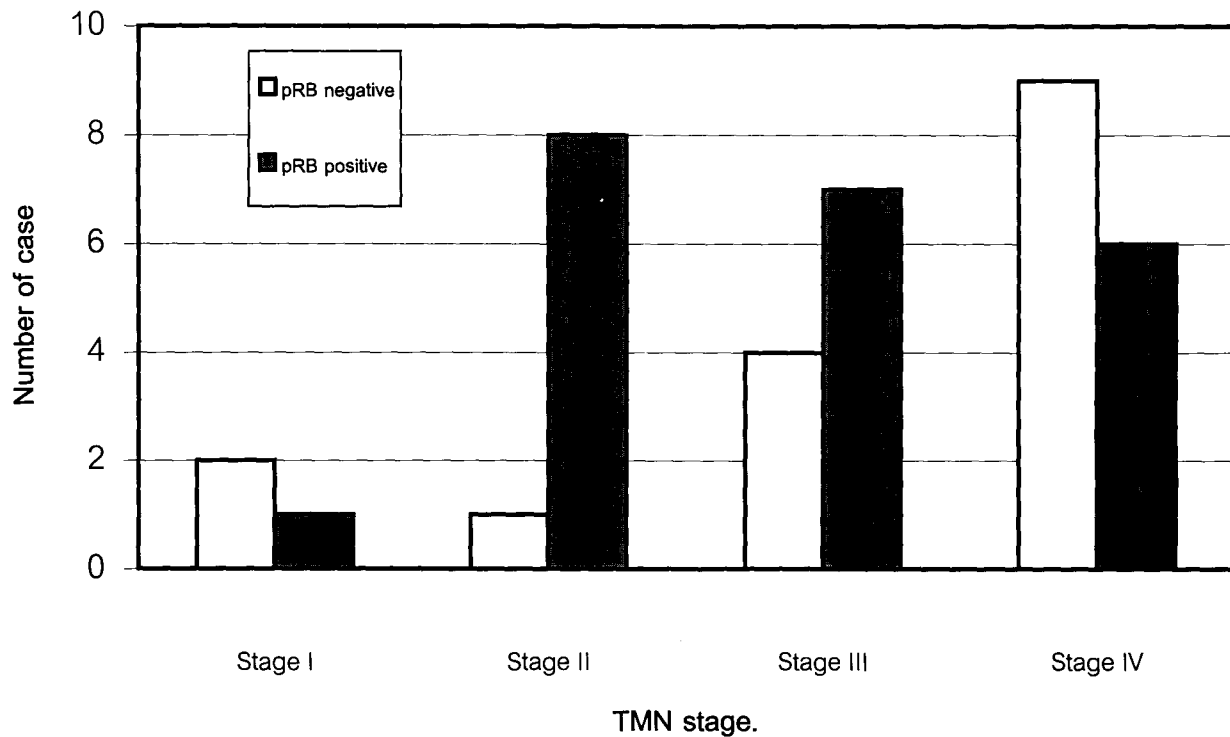

Figure 2. The pRB expression in TMN stage. The low stage group (stage I and II) demonstrates the tendency of pRB positive while the high stage (stage III and IV) shows the trend of pRB negative.

Discussion

The *RB* gene is located on chromosome 13, includes 27 exons, and encompasses approximately 200 kb. Because of its large size detailed molecular genetic analysis is difficult. Loss of *RB* function in tumor cells has been determined by loss of heterozygosity (LOH), Southern blot, Northern blot, Western blot or immunoprecipitation analysis. However, the detection of *RB* gene using these molecular techniques has been limited by time-consuming from its large size and contamination with non-neoplastic tissues.⁽¹⁶⁾ Immunohistochemical analysis of pRB expression offers a practical alternative for studying its status, but this method also has limitations. The vast majority of reported *RB* mutations result in a complete absence of the pRB expression

which is reflected as a lack of nuclear staining in immunohistochemical analysis.⁽⁹⁻¹⁰⁾ Furthermore, in a small number of cases, *RB* gene mutation may result in the production of a truncated protein or a full-length mutant protein.⁽¹⁷⁾ In these cases immunohistochemical analysis may not be able to distinguish mutant protein from wild-type protein.⁽¹⁸⁾ Consequently, in a relatively small percentage of cases, nuclear reactivity may be observed even in the presence of a mutation. Nonetheless, with the proper staining, immunohistochemical analysis of the pRB expression generally provides an accurate reflection of *RB* status.

The *RB* gene was first defined as a tumor suppressor gene and was originally described in retinoblastoma, a rare childhood tumor of the eye.^(6, 9) More recently, alterations in *RB* have been observed

in a variety of human neoplasms.⁽¹⁹⁾ There are reports that the pRB alteration is associated with poor prognosis in some cancers, such as carcinomas of the urinary bladder,⁽²⁰⁾ lung,⁽²¹⁾ breast,⁽²²⁾ prostate⁽²³⁾ and liver.⁽²⁴⁾ However, there are few studies which have examined the *RB* gene and pRB expression in NPC.^(14,25) Clinical and experimental data suggest EBV as an important etiologic agent for NPC.⁽³⁾ EBV is a DNA virus belonging to the Herpes virus group, it encodes a number of transformation associated proteins, designated EBV nuclear antigen 1-6 (EBNA-1-6). EBNA-5 protein (alternatively designated EBNA-LP) can form a molecular complex with the retinoblastoma protein.⁽²⁶⁾ Since the mutational or other alterations of *RB* gene are not common in nasopharyngeal carcinogenesis,^(14,25) the mechanisms of impairment of pRB function involved by EBV proteins might be the important role. We determined to examine the pRB expression in formalin-fixed, paraffin-embedded tissue sections of 38 NPC cases and its intensity of expression was correlated with the characteristics of the patients. Although our data could not demonstrate statistical significance between the pRB expression and patients' characteristics, the tendency of the alteration of its expression was shown to be higher in the more than 40 year old group and the high TMN stages (III and IV). Our data demonstrated alteration of expression during the early stage [stage I: the alteration of pRB expression was found in 2 of 3 (66.7%); stage II: the alteration of pRB expression was shown in 1 of 9 (11.1%)]. However, the pRB alteration in stage I is higher than in stage II in our study due to too small number of cases in stage I. Usually, the stage I cancer is found hardly in developing country where the people decide to look for the

diagnosis lately. In addition, the altered pRB expression we demonstrated in 16 of 38 (42.1%) cases. Our study suggested that the role of the pRB protein in NPC was an early important event and may be related to the severity of the cancer. Our finding was different from the previous study⁽¹⁴⁾ that concluded the rare *RB* gene alterations in NPC. Possible explanations may be the small number of cases (7 cases) of that study, the different method used, and the different patients' characteristics. The more important explanation might involve the pRB inactivation mechanisms. First is the disruption by pRB phosphorylation, second by viral oncoprotein binding to pRB, and finally by mutation of *RB* genes.⁽¹⁹⁾ Since EBV appears to be an important etiological factor,⁽³⁾ the viral oncoprotein binding to pRB might be the main mechanism to inactivate pRB functions. Further study of EBV pathogenesis of NPC should be an important approach to understand the multistage carcinogenesis of this cancer.

References

1. Fandi A, Altum M, Azli N, Armand JP, Cvitkovic E. Nasopharyngeal cancer epidemiology staging and treatment. *Semin Oncol* 1994 Jun; 21 (3): 382 - 97
2. Varovud N. Cancer in the Far East, In: Sikora K, Haliman KE, eds. *Treatment of Cancer*. 2nd ed, London, Chapman and Hall Medical, 1990; 887 - 94
3. Liebowitz D. Nasopharyngeal carcinoma: the Epstein-Barr-virus association. *Semin Oncol* 1994 Jun; 21 (3): 376 - 81
4. Porter MJ, Field JK, Leung SF, Lo D, Lee JC, Spandidos DA, Van Hasselt CA. The detection

- of the c-myc and ras oncogenes in nasopharyngeal carcinoma by immunohistochemistry. *Acta Otolaryngol* 1994 Jan; 114(1): 105 - 9
5. Mutirangura A, Tanunyutthawongese C, Pornthanasem W, Kerekhanjanarong V, Sriuranpong V, Yenrudi S, Supiyaphun P, Voravud N. Genomic alterations in nasopharyngeal carcinoma: loss of heterozygosity and Epstein-Barr - virus infection. *Br J Cancer* 1997; 76(6): 770 - 6
 6. Knudson AG Jr. Hereditary cancer, oncogenes and antioncogenes. *Cancer Res* 1985 Apr; 45(4): 1437 - 43
 7. Lee WH, Shew JY, Hong FD, Sery TW, Donoso LA, Young LJ, Brookstein R, Lee EY. The retinoblastoma susceptibility gene encodes a nuclear phosphoprotein associated with DNA binding activity. *Nature* 1987 Oct 15-21; 329(6140): 642 - 5
 8. Mihara K, Cao XR, Yen A, Chandler S, Driscoll B, Murphree AL, Tang A, Fung YKT. Cell cycle-dependent regulation of phosphorylation of the human retinoblastoma gene product. *Science* 1989 Dec 8; 246(4935): 1300 - 3
 9. Fung YKT, Murphree AL, T'Ang A, Qian J, Hinrichs SH, Benedict WF. Structural evidence for the authenticity of the human retinoblastoma gene. *Science* 1987 Jun 26; 236(4809): 1657 - 61
 10. Hashimoto T, Takahashi R, Yandell DW, Xu HJ, Hu SX, Gunnell S, Benedict WF. Characterization of intragenetic deletions in two sporadic germinal mutational cases of retinoblastoma resulting in abnormal gene expression. *Oncogene* 1991 Mar; 6(3): 463 - 9
 11. Gleich LL, Li YQ, Biddinger PW, Gartside PS, Stambrook PJ, Pavelic ZP, Gluckman JL. The loss of heterozygosity in retinoblastoma and p53 suppressor genes as a prognostic indicator for head and neck cancer. *Laryngoscope* 1996 Nov; 106(11): 1378 - 81
 12. Yokoyama J, Shiga K, Sasano H, Suzuki M, Takasaka T. Abnormalities and the implication of retinoblastoma locus and its protein product in head and neck cancers. *Anticancer Res* 1996 Mar-Apr; 16(2): 641 - 4
 13. Yoo GH, Xu HJ, Brennan JA, Westra W, Hruban RH, Koch W, Benedict WF, Sidransky D. Infrequent inactivation of the retinoblastoma gene despite frequent loss of chromosome 13q in head and neck squamous cell carcinoma. *Cancer Res* 1994 Sep 1; 54(17): 4603 - 6
 14. Sun Y, Hegamyer G, Colburn NH. Nasopharyngeal carcinoma shows no detectable retinoblastoma susceptibility gene alterations. *Oncogene* 1993 Mar; 8(3):791 - 5
 15. Shi SR, Cote RJ, Yang C, Chen C, Xu HJ, Benedict WF, Taylor CR. Development of an optimal protocol for antigen retrieval: a "test battery" approach exemplified with reference to the staining of retinoblastoma protein (pRb) in formalin-fixed paraffin sections. *J Pathol* 1996 Jul; 179(3): 347 - 52
 16. Greadts J, Hu S-X, Lincoln CL, Benedict WF, Xu H-J. Aberrant RB gene expression in routinely processed, archival tumor tissues determined by three different anti-RB antibodies. *Int J Cancer* 1994; 58: 161 - 7
 17. Kaye FJ, Kratzke RA, Gerster JL, Horowitz JM. A

- single amino acid substitution results in a retinoblastoma protein defective in phosphorylation and oncoprotein binding. Proc Natl Acad Sci USA 1990 Sep; 87(17): 6922
18. Geradts J, Kratzke RA, Crush-Stanton S, Wen SF, Lincoln CE. Wild-type and mutant retinoblastoma protein in paraffin sections. Mod Pathol 1996 Mar; 9(3): 339 - 47
19. Sellers WR, Kaelin WG Jr. Role of the retinoblastoma protein in the pathogenesis of human cancer. J Clin Oncol 1997 Nov; 15(11): 3301-12
20. Presti JC Jr, Reuter VE, Galan T, Fair WR, Cordon-Carso C. Molecular genetic alterations in superficial and locally advanced bladder cancer. Cancer Res 1991 Oct 1; 51(19): 5405-9
21. Yokota J, Akiyama T, Fung YK, Bendict WF, Namba Y, Hanaka M, Wada M, Terasaki T, Shimosato Y, Sugimura T, et al. Altered expression of the retinoblastoma (RB) gene in small-cell carcinoma of the lung. Oncogene 1988 Oct; 3(4): 471 - 3
22. Lee EYHP, To H, Shew JY, Bookstein R, Scully P, Lee WH. Inactivation of the retinoblastoma susceptibility gene in human breast cancers. Science 1988 Jul; 241(8): 218 - 21
23. Bookstein R, Rio P, Madreperla S, Hong F, Allred C, Grizzle WE, Lee WH. Promoter deletion and loss of retinoblastoma gene expression in human prostate carcinoma. Proc Natl Acad Sci USA 1990 Oct; 87(19): 7762 - 6
24. Zhang X, Xu HJ, Murahami Y, Sachse R, Yashima K, Hirohashi S, HuSX, Benedict WF, Sekiya T. Deletions of chromosome 13q mutations in RB1 and RB protein state, in human hepatocellular Carcinoma. Cancer Res 1994 Aug 1; 54(15): 4177 - 82
25. Mutirangura A, Charuruks N, Shuangshoti S, Sakdikul S, Chatsantikul R, Pornthanakesem W, Sriuranpong V, Supiyaphun P, Voravud N. Identification of distinct regions of allelic loss on chromosome 13q in nasopharyngeal cancer from paraffin embedded tissues. Int J Cancer 1999; 83: 210 - 4