

Diffuse panbronchiolitis in Thailand: Report of two cases and review of the literatures

Yavarace Vongsivavilas*

Saowanee Yenrudi**

Vongsivavilas Y, Yenrudi S. Diffuse panbronchiolitis in Thailand: Report of two cases and review of the literatures. Chula Med J 2005 May; 49(5): 289 - 301

Diffuse panbronchiolitis (DPB) is a chronic inflammatory disease of small airway of unknown etiology. It is characterized by chronic inflammatory reaction involving all layers of the respiratory and terminal bronchioles. We report two cases of DPB, diagnosed by surgical lung biopsies. Being more familiar with this entity, it would be possible to make an accurate diagnosis of DPB. Whenever questionable, surgical lung biopsy should be done to establish the diagnosis especially in Thailand where the prevalence of Tuberculosis is high. Once the correct diagnosis is made, the treatment is more promising. Long-term low dose of macrolides has been shown to be effective for the treatment of patient with DPB.

Keywords: *Diffuse panbronchiolitis, Small airway disease, Bronchiolectasis, Chronic obstructive lung disease, Lung.*

Reprint request: Vongsivavilas Y. Department of Pathology, Chest Disease Institute,
Department of Medical Services, Ministry of Public Health, Nonthaburi,
Thailand

Received for publication. October 10, 2004.

* Department of Pathology, Chest Disease Institute, Department of Medical Services, Ministry of Public Health, Nonthaburi, Thailand

** Department of Pathology, Faculty of Medicine, Chulalongkorn University

เขาวเรศ วงศ์ศิวัชวิลาส, เสาวณีย์ เอ็นฤดี. โรคหลอดลมฝอยอักเสบในประเทศไทย:
รายงานผู้ป่วย 2 รายและบททวนวารสารการแพทย์. จุฬาลงกรณ์เวชสาร 2548 พ.ค; 49(5):
289 - 301

โรคหลอดลมฝอยอักเสบ (DPB) คือโรคอักเสบเรื้อรังของทางเดินหายใจขนาดเล็ก โดยไม่ทราบสาเหตุ โรคนี้มีการอักเสบเรื้อรังตลอดทุกชั้นของผนังหลอดลมฝอย เราได้รายงานผู้ป่วย DPB 2 ราย ซึ่งวินิจฉัยได้ด้วยการตรวจชิ้นเนื้อปอด การรู้จักคุ้นเคยกับโรคนี้ก็ทำให้สามารถให้การวินิจฉัยโรค DPB อย่างถูกต้องได้ เมื่อไรก็ตามที่การวินิจฉัยโรคยังไม่ได้ผลแน่นอน ก็ควรที่จะตัดชิ้นเนื้อปอดมาตรวจชิ้นเนื้อเพื่อให้ได้การวินิจฉัยที่ถูกต้อง โดยเฉพาะอย่างยิ่งในประเทศไทยที่มีอุบัติการณ์ของวัณโรคสูง เมื่อได้วินิจฉัยถูกต้องแล้วการรักษาจะได้ผลดี การใช้ macrolides ด้วยขนาดยาต่ำแต่ในระยะยาวให้ผลในการรักษาผู้ป่วยโรค DPB ได้เป็นอย่างดี

คำสำคัญ : โรคหลอดลมฝอยอักเสบ, โรคหลอดลมฝอย, หลอดลมฝอยขยายตัว, โรคหลอดลมหายใจอุดกั้น, ปอด

Diffuse panbronchiolitis (DPB) is a chronic inflammatory disease of small airways of unknown etiology. It is characterized by inflammatory process restricted largely to the respiratory and terminal bronchioles. Clinical features of DPB include chronic productive cough with mucopurulent sputum, dyspnea on exertion, and diffuse micronodular opacities in the background of hyperinflated lungs on chest radiography. Spirometry shows obstructive or mixed obstructive-restrictive patterns with marked abnormalities of gas exchange.⁽¹⁻²⁾

DPB has been described in Japan since the early 1960's.⁽²⁻⁶⁾ Although, it has been well recognized among Japanese and later among Chinese,⁽⁷⁻¹⁰⁾ only sporadic cases have been reported in Koreans,^(11, 12) Caucasians,^(13, 14) African-Americans and Hispanics.^(14,15) In Thailand, the first three cases of DPB were reported in 1999 by Chantarotorn et al.⁽¹⁶⁾ The Thai profile included two Thai patients and one Chinese immigrant. The paucity of well documented cases of DPB in Thailand and other countries outside Japan could reflect a lack of awareness of this disease among chest physicians, radiologists, and pathologists. Alternatively, DPB may be truly uncommon outside Japan. Whatever it is, rapid and accurate diagnosis of DPB is of paramount importance. Unrecognized DPB carries serious consequences as this condition is highly responsive to treatment with long-term low dose of erythromycin or other macrolides but progressively worse or may be fatal if untreated.⁽¹⁷⁻²⁰⁾ We therefore report two histologically proved cases of DPB in Thai patients, diagnosed by surgical (open and video-assisted thoracoscopic) lung biopsies. We also did an extensive review of the literatures and addressed

diagnostic points.

Case 1

A 65-year-old Thai married woman had had the history of productive cough with green sputum and dyspnea on exertion for 20 years. Her symptoms were progressively worse in the past 6 years. She was a farmer who denied drinking, smoking or any other medical illness. She had been treated as a case of chronic bronchitis and was later referred to this hospital. She admitted of having chest pain, fever, excessive sweating and a loss of appetite in the past month. Physical examination revealed rhonchi and crackles of lungs and no clubbing of the fingers. Chest X-rays showed diffuse fine nodular opacities of both lungs. She was given amoxicillin and liquid expectorant to take at home and was told to return for further investigation. A complete blood count revealed mild anemia. Chemistry profiles were within normal limits. Sputum examination for acid-fast bacilli was negative on three occasions. Hemophilus influenzae was isolated from sputum culture. Carcinoembryonic antigen (CEA) was 5.3 (normal 0-5 ng/ml). Her clinical data are shown, (Table 1). Pulmonary function test was consistent with a mixed obstructive and restrictive pattern, (Table 2). High-resolution computed tomographic (HRCT) scan was compatible with small airway disease, (Figure 1). She did not respond to the initial treatment with oral antibiotic and expectorant. An open lung biopsy at the right upper lobe demonstrated changes of DPB, (Figure 2-4). She was treated with 30 mg/day of prednisone for one month with no improvement. Upon her return, an additional one-month supply of roxithromycin and prednisone was given. She was thereafter lost to follow-up.

Table 1. Clinical findings of patients with diffuse panbronchiolitis.

| Clinical Data | Case 1 | Case 2 |
|----------------------------|-----------------------------------|--------------------------------|
| Age | 65 | 60 |
| Gender | Female | Male |
| Race | Thai | Thai |
| Occupation | Farmer | Farmer |
| Symptoms | | |
| Chronic cough | Yes | Yes |
| Sputum | Green, Large amount | Green, 180 ml/day |
| Dyspnea | Yes | Yes |
| Chest pain | 1 month | No |
| Fever | 1 month | No |
| Weight loss | 6 kgs in 1 years | No |
| Duration of illness | 20 years | 6 years |
| Co-existent with sinusitis | Not known | Maxillary sinusitis, bilateral |
| History of smoking | Never smoker | Never smoker |
| Physical Examination | | |
| Rhonchi and crackles | Yes | Yes |
| Wheezing | No | Yes |
| Clubbing of the fingers | No | No |
| Melioid titer | NA | Negative |
| Rheumatoid factor | NA | Negative |
| Mycoplasma titer | NA | Less than 1:40 |
| Cold agglutinin | NA | Less than 1:32 |
| Sputum Exam for AFB | Negative 3 times | Negative 3 times |
| Sputum Culture | <i>Hemophilus influenzae</i> | <i>Moraxella catarrhalis</i> |
| Electrocardiogram | Sinus Tachycardia, occasional PVC | Within normal limit |

Abbreviations: NA = Not available

AFB = Acid-fast bacilli

PVC = Premature ventricular contraction.

Table 2. Pulmonary function test.

| Pulmonary function test | Case 1 | | | | Case 2 | | | | | |
|-------------------------------|------------------|------|------------------|-------|------------------|--------|--------------------------|------|--------|--|
| | Before treatment | | Before treatment | | Before treatment | | 3 months after treatment | | | |
| | Pred | Best | % Pred | Pred | Best | % Pred | Pred | Best | % Pred | |
| Spirometry | | | | | | | | | | |
| FVC(Liters) | 2.40 | 1.28 | 53% | 3.36 | 1.91 | 57% | 3.31 | 2.16 | 65% | |
| FEV1 (Liters) | 1.72 | 0.81 | 47% | 2.53 | 1.01 | 40% | 2.46 | 2.11 | 86% | |
| FEV1 / FVC (%) | 73 | 63 | | 74 | 53 | | 74 | 98 | | |
| PEF (Liters/Second) | 5.00 | 1.16 | 23% | 6.57 | 1.15 | 17% | 6.50 | 5.98 | 92% | |
| Lung Volumes | | | | | | | | | | |
| VC(Liters) | 2.40 | 1.28 | 53% | 3.36 | 2.00 | 59% | 3.31 | 2.26 | 68% | |
| TLC (Liters) | 3.86 | 3.60 | 93% | 4.55 | 4.41 | 97% | | | | |
| RV(Liters) | 1.47 | 2.32 | 158% | 1.70 | 2.41 | 141% | | | | |
| RV/TLC (%) | 39 | 64 | | 36 | 55 | | | | | |
| Diffusion | | | | | | | | | | |
| DLCO (ml / Minute / mmHg) | 11.30 | 7.70 | 68% | 17.00 | 10.90 | 64% | | | | |
| DLCO / VC (L / Minute / mmHg) | 3.79 | 4.25 | 112 | 3.96 | 3.65 | 92 | | | | |

Abbreviations: FVC = forced vital capacity

FEV1 = forced expiratory volume at 1 second

PEF = peak expiratory flow

VC = vital capacity;

TLC = total lung capacity

RV = residual volume

DLCO = diffusion limitation of carbon monoxide (measures diffusion capacity of the lung).

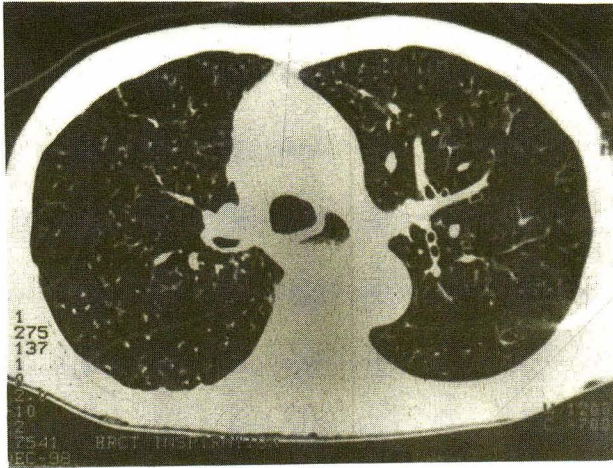

Figure 1. Inspiratory HRCT of case 1 shows numerous small round and branching linear opacities throughout both lungs, typical of the 'tree-in-bud' pattern of small airway disease. Slight dilatation of small bronchi is also seen.



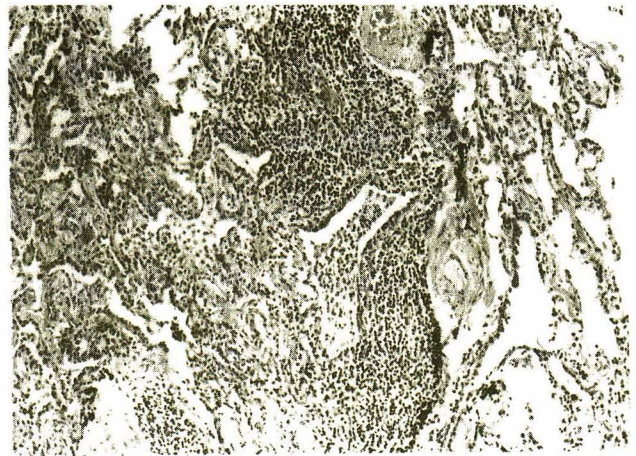

Figure 2. Open lung biopsy of case 1 shows localization of chronic inflammation to the respiratory bronchiole (RB) and the adjacent tissue. Dilated RB containing acute inflammatory exudate is seen. RB is markedly dilated and its diameter is much larger than its companion pulmonary artery branch at its top, (H&E section X100).



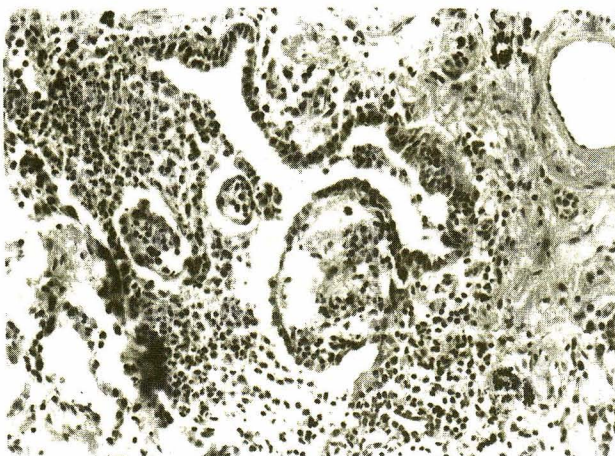

Figure 3. Open lung biopsy of case 1 shows peri-bronchiolar inflammation and dilated RB containing lots of neutrophils, macrophages, and mucus, (H&E section X 200).

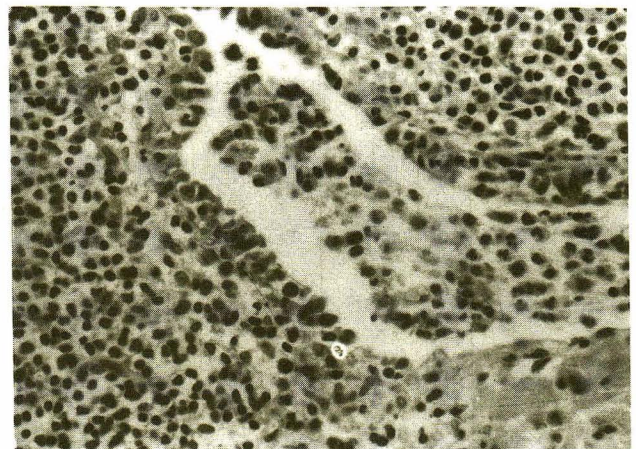

Figure 4. Open lung biopsy of case 1 shows dilated RB and peri-bronchiolar infiltrates with chiefly lymphocytes, mononuclear cells and some plasma cells. Neutrophils are present in the bronchiolar epithelium and bronchiolar lumen, (H&E section X 600).

Case 2

A 60-year-old Thai married man was referred to this hospital with the history of chronic productive cough with green sputum, exertional dyspnea, nose congestion, and post-nasal drainage for 6 years. His symptoms were progressively worse in the past year. He admitted of losing weight about 6 kilograms in one year. He was given ampicillin and bronchodilator with slight improvement. However, because of persistent dyspnea and productive cough, he was referred to this hospital. He was a farmer who denied drinking, smoking or any other medical illness. Physical examination revealed rhonchi and wheezing of lungs and no clubbing of the fingers. His complete blood count and chemistry profiles were within normal limits. Sputum examination for acid-fast bacilli was negative on three occasions. *Moraxella catarrhalis* was isolated from sputum culture. Rheumatoid factor was negative. Mycoplasma titer was less than 1:40 and

cold agglutinin was less than 1:32. His clinical data are shown, (Table 1). Pulmonary function test was compatible with a mixed obstructive and restrictive pattern, (Table 2). Chest X-rays revealed diffuse micronodular infiltrates of both lungs in the background of hyperinflated lungs. Sinus X-rays showed bilateral maxillary sinusitis. HRCT scan is shown, (Figure 5). A video-assisted thoracoscopic (VAT) lung biopsy at the right lower lobe demonstrated changes of DPB, (Figure 6). He was treated with low dose erythromycin for three months with miraculous improvement. His productive cough and dyspnea improved after one month of treatment. After 3 months of treatment, he no longer had dyspnea or cough and a repeat lung function test demonstrated marked improvement, (Table 2). A repeat chest radiograph showed completely clear up of the lung infiltrates. Further follow-up is not available.

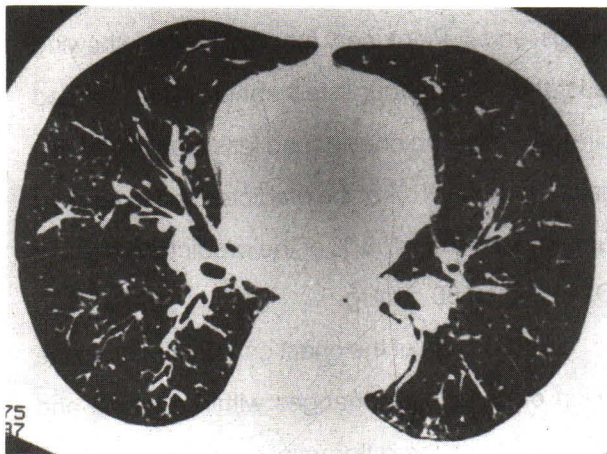

Figure 5. Expiratory HRCT of lower lung of case 2 shows diffuse centrilobular nodules and branching linear opacities throughout both lungs, typical of the 'tree-in-bud' pattern of small airway disease. Dilatation and thickening of small bronchi and bronchioles are observed. This expiratory film also shows multiple areas of air trapping.

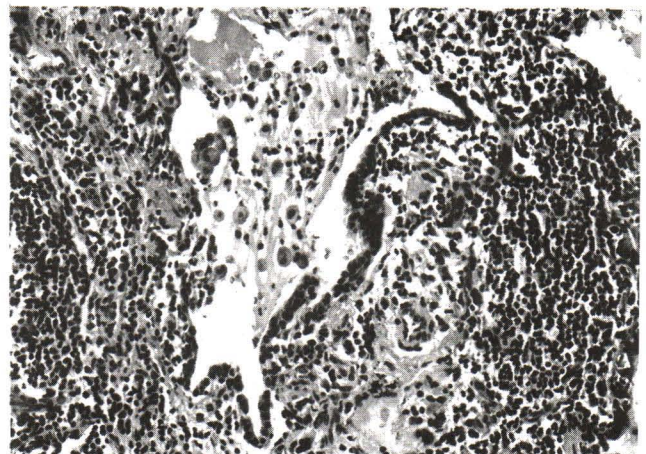

Figure 6. VAT lung biopsy of case 2 shows a markedly dilated RB containing neutrophils, macrophages, and mucus, and chronic inflammation involving the entire bronchiolar wall. A partial destruction of bronchiolar epithelium is noted, (H&E section X 400).

Discussion

The name 'diffuse panbronchitis' (DPB) was first proposed as a new distinct entity in Japan in 1969. Diffuse refers to the distribution of the lesion throughout both lungs and pan refers to spreading of inflammatory reaction to all layers of the respiratory bronchioles and the surrounding tissue. As macrolides treatment is effective for DPB, familiarity with its clinical and pathologic features is urgently needed.

Homma et al reported a collection of more than 1,000 probable cases of DPB after a nation-wide survey of Japan in 1983.⁽²⁾ They found 82 histologically confirmed cases in their surveys from 1978 through 1980. DPB appears to be almost restricted to the Japanese and less common among other Asians. It is also rare in North America and Europe. An increase Bw54 or Bw54-related haplotype was seen among patients with DPB and juvenile onset diabetes mellitus.⁽²¹⁾ The association of DPB with chronic sinusitis was found in 75 % to 78 % of cases.^(2, 10) Other diseases seen in association with DPB included ulcerative colitis,⁽²²⁾ Churg-Strauss syndrome,⁽²³⁾ Sjogren's syndrome,⁽²⁴⁾ adult T-cell leukemia,⁽²⁵⁾ and non-Hodgkin's lymphoma.⁽²⁶⁾

Bronchiolitis in infants is common worldwide and well recognized. However, chronic respiratory bronchiolitis in adults has not been thoroughly familiar with. In 1971, Macklem et al reported seven cases of small airway diseases under the generic name of chronic obstructive disease of small airways.⁽²⁷⁾ Two years later, Gosink et al reported idiopathic cases of obstructive airway disease under the name 'idiopathic bronchiolitis obliterans'.⁽²⁸⁾ In 1983, Homma et al commented that four of the seven cases reported by Macklem et al and two reported cases by Gosink et

al were most likely the examples of DPB as defined in their publication.⁽²⁾ In 1994, Iwata et al reported seven cases of DPB and twenty examples of DPB-like lesion found in a large review of cases with diffuse lung disease.⁽²⁹⁾ In their report, three out of seven cases were definite DPB cases both clinically and pathologically. The remaining four cases showed typical histopathologic features of DPB but lacked several clinical criteria.

The diagnosis of DPB is not always easy to establish. The clinical diagnostic criteria for DPB as proposed by Homma et al in 1983 have been very helpful.⁽²⁾ DPB has been accepted as a clinicopathologic entity with the following clinical diagnostic criteria⁽²⁾: 1. symptoms of chronic productive cough and exertional dyspnea; 2. Physical signs of rales and rhonchi; 3. a chest radiograph showing diffusely disseminated fine nodular shadows, chiefly in the lower lung fields with hyperinflation of the lungs; and 4. Pulmonary function studies showing at least three of the four listed abnormalities: forced expiratory volume in one second less than 70 %, vital capacity less than 80 % of the predicted value, residual volume greater than 150 % of the predicted value, or PaO₂ less than 80 mmHg.

HRCT scan of the chest can demonstrate the location of pathologic changes within a lobule and may be helpful in the differential diagnosis of diffuse lung diseases, thus a valuable diagnostic tool for DPB.⁽³⁰⁻³³⁾ Xie et al reported that based on clinical diagnostic criteria, DPB was clinically considered prior to histopathologic diagnosis in only 22 % of patients with the remaining 78 % of cases missed or mistaken for other diseases.⁽¹⁰⁾ Apparently, clinical and radiological features of DPB overlap among other

group of chronic obstructive conditions of lungs, such as chronic bronchitis, bronchial asthma, emphysema, bronchiectasis, and bronchiolitis obliterans.

It has become increasingly recognized that some cases of DPB diagnosed solely on clinical findings are in fact examples of bronchiectasis and chronic cellular bronchiolitis, and on the other hand, some cases that do not fulfil the clinical diagnostic criteria of DPB show typical pathologic features of DPB.⁽²⁹⁾ The question is what would be the gold standard for the diagnosis of DPB. We must be well aware to the fact that DPB was first defined on histopathologic basis and clinical diagnostic criteria later developed from the study of those histologically confirmed cases.⁽²⁾ In addition, histopathologic features of DPB are quite distinct. Therefore, histopathologic confirmation of the diagnosis is of fundamentally importance. Unfortunately, surgical (open or VAT) lung biopsy is not always practical for all cases.

Transbronchial lung biopsy (TBLB) may be an alternative approach to obtaining specimen for the diagnosis. The problem is TBLB specimens are generally not large enough to allow an adequate observation of small airway disease and reach a definitive diagnosis of DPB. It oftentimes discloses a non-specific inflammation. In fact, eight of nine reported cases by Xie et al had TBLB done before surgical lung biopsies and showed non-specific inflammation.⁽¹⁰⁾ Randhawa et al reported three cases of DPB diagnosed by open lung biopsies.⁽³⁴⁾ Their report indicated that two of the three patients had non-diagnostic TBLB but subsequent open lung biopsy showed DPB. TBLB is useful in excluding infection, whereas surgical lung biopsy demonstrates more

detail of pathology patterns associated with DPB. We agree with most authors' recommendation that in difficult cases, the diagnosis of DPB should be based on clinicopathological features and the exclusion of other diseases.^(10, 29, 34)

We would like to emphasize that the pathologist's approach to diagnosing a diffuse lung disease requires the integration of clinical and radiological information with histopathologic findings. HRCT images generally reflect gross morphologic features and equate to the gross examination of the lung by the pathologist. In case of atypical clinical manifestations, the diagnosis of DPB must rely on histopathologic features.

We have presented two cases of DPB which was considered clinically to represent diffuse interstitial lung disease. Although, clinical diagnosis of our reported cases was not made prior to the surgical lung biopsies, they were considered definite cases of DPB after a retrospective review of clinical and radiological data. Summary of diagnoses according to clinical, radiological and pathological features are shown, (Table 3). Diagnosing lung diseases in Thai patients is one of the most difficult tasks that physicians have encountered as it is well known that Tuberculosis is the great imitator and its prevalence is high in Thailand.

The surgical lung biopsies of our reported cases demonstrated thickening of bronchiolar wall with infiltration of chiefly lymphocytes, some plasma cells, and mononuclear cells, and extension of the inflammatory process into peribronchiolar area, the adjacent alveoli and interstitium. The inflammatory process restricted in its distribution to the respiratory and terminal bronchioles.

Table 3. Summary of diagnoses according to clinical, radiological and pathological features.

| Diagnosis | Case 1 | Case 2 |
|-------------------|--|--|
| Clinical | Diffuse interstitial lung disease Chronic bronchitis | Diffuse interstitial lung disease Emphysema Miliary Tuberculosis Idiopathic interstitial fibrosis |
| Radiological | | |
| Chest X-rays | Diffuse fine nodular opacities in the background of hyperinflated lungs. | Same |
| HRCT of the chest | Bronchiolitis obliterans Diffuse panbronchiolitis | Pulmonary Tuberculosis Viral pneumonia Hypersensitivity pneumonitis Diffuse panbronchiolitis |
| Pathological | Diffuse panbronchiolitis Other diseases such as Tuberculosis, Bronchiolitis obliterans, Bronchiectasis, Extrinsic allergic alveolitis are excluded. | Same |

Other prominent features of our reported cases included bronchiolectasis of the respiratory bronchioles and the terminal bronchioles, intraluminal plugging of mucus and neutrophils, and infiltration of neutrophils in the bronchiolar epithelium. There were no eosinophils or microgranulomas to suggest extrinsic allergic alveolitis. The cases did not fit into the spectrum of bronchiolitis obliterans because there were no plugs of organized connective tissue and inflammatory cells in the bronchiolar lumen that obliterated the terminal airways. Finally, there was no granuloma seen in the biopsy specimens.

Same as some other reports,^(10, 29) we did not see foamy macrophages in case 1 and found only few of them in case 2. Although, the accumulation of foamy macrophages is a distinct feature of DPB, it is not specific for this condition since similar changes

can occur in association with other diseases such as cystic fibrosis and bronchiectasis. Occasional foci of interstitial foam cells associated with acute inflammation and intraluminal granulation tissue were reported in the cases of Wegener's granulomatosis, bronchocentric granulomatosis, and Hodgkin's disease.⁽²⁹⁾ A helpful diagnostic clue to DPB is seen by low-power microscopy which shows fine nodules of inflammatory infiltrates around the respiratory and terminal bronchioles and normal or hyper-distended alveoli in the intervening lung parenchyma.

The findings of bronchiolectasis and bronchiolar plugging of mucus and neutrophils in DPB have been well recognized but the presence of neutrophilic infiltration in the bronchiolar epithelium has not previously been described. Perhaps, it has been overlooked or considered a trivia. We believe this

finding is significant and it is consistent with the most recent report of Kim, et al who examined the relationship between epidermal growth factor receptor (EGFR) expression in the bronchiolar epithelium with neutrophilic inflammation and mucus hypersecretion in the tissue of DPB patients.⁽³⁵⁾ They suggested that mucus hypersecretion was due to goblet cell metaplasia and degranulation of goblet cells that were closely associated with bronchiolar neutrophilic inflammation and EGFR expression. Although, bronchiolar neutrophilic inflammation is probably not the original cause of DPB, it most likely plays an importance role in the pathogenesis of DPB. More research is needed and hopefully will shed some light onto the genuine etiology of this condition.

Being more familiar with this entity, it would be possible to make an accurate diagnosis of DPB. Whenever questionable, surgical lung biopsy should be done to establish the diagnosis especially in Thailand where the prevalence of Tuberculosis is high. Once the correct diagnosis is made, the treatment is more promising.

References

1. Homma H. Diffuse panbronchiolitis (diffuse respiratory bronchiolitis) —a disease of the transit zone in the lung (author's transl). *Nippon Naika Gakkai Zasshi* 1976 Jul 10; 65(7): 645 - 59
2. Homma H, Yamanaka A, Tanimoto S, Tamura M, Chijimatsu Y, Kira S, Izumi T. Diffuse panbronchiolitis. A disease of the transitional zone of the lung. *Chest* 1983 Jan;83(1):63-9
3. Homma H. Diffuse panbronchiolitis. *Jap J Thorac Dis* 1975; 13: 383 - 95
4. Homma H. Definition of diffuse panbronchiolitis. *Jap J Intern Med* 1976; 65: 645 - 59
5. Homma H. Bronchiolitis, especially on clinical feature of diffuse panbronchiolitis. *Respir Circ* 1977; 25: 37 - 42
6. Yamanaka A, Saiki S, Okamoto K. Characteristics of the small airway area and etiology of airway diseases. *Nippon Rinsho* 1978 Jun 10;36(6): 2427 - 33
7. Tsang KW, Ooi CG, Ip MS, Lam WK, Ngan H, Chan EY, Hawkins B, Ho CS, Amitani R, Tanaka E, et al. Clinical profiles of Chinese patients with diffuse panbronchiolitis. *Thorax* 1998 Apr; 53(4): 274 - 80
8. Wang HD, Sun TY, Miao JZ. Diffuse panbronchiolitis diagnosed by open lung biopsy [abstract]. The 4th Congress of the Asian Pacific Society of Respiriology, 4-8 October 1996, Beijing, China. China: Asia Pacific Society of Respiriology, 1996: 47
9. Chern MS, Yuen KH, Hsu YT, Li WY, Perng RP, Chang T. Radiology of diffuse panbronchiolitis: experience in VGH-Taipei. *Zhonghua Yi Xue Za Zhi (Taipei)* 1992 Dec; 50(6): 469 - 74
10. Xie GS, Li LY, Liu HR, Zhang WH, Zhu YJ. Diffuse panbronchiolitis with histopathological confirmation among Chinese. *Chin Med J (Engl)* 2004 Sep; 117(9): 1299 - 303
11. Sugiyama Y, Takeuchi K, Yotsumoto H, Takaku F, Maeda H. A case of diffuse panbronchiolitis in a second generation Korean male. *Nihon Kyobu Shikkan Gakkai Zasshi* 1986 Feb;24(2):183 - 7
12. Kim YW, Han SK, Shim YS, Kim KY, Han YC, Seo JW, Im JG. The first report of diffuse

- panbronchiolitis in Korea: five case reports. Intern Med 1992 May; 31(5): 695 - 701
13. Sandrini A, Balter MS, Chapman KR. Diffuse panbronchiolitis in a Caucasian man in Canada. Can Respir J 2003 Nov-Dec;10(8): 449 - 51
 14. Fitzgerald JE, King TE Jr, Lynch DA, Tuder RM, Schwarz MI. Diffuse panbronchiolitis in the United States. Am J Respir Crit Care Med 1996 Aug;154(2 Pt 1): 497 - 503
 15. Homer RJ, Khoo L, Smith GJ. Diffuse panbronchiolitis in a Hispanic man with travel history to Japan. Chest 1995 Apr;107(4):1176 - 8
 16. Chantarotorn S, Palwatwichai A, Vattanathum A, Tantamacharik D. Diffuse Panbronchiolitis, the first case reports in Thailand. J Med Assoc Thai 1999 Aug; 82(8): 833 - 8
 17. Kudoh S, Uetake T, Hagiwara K, Hirayama M, Hus LH, Kimura H, Sugiyama Y. [Clinical effects of low-dose long-term erythromycin chemotherapy on diffuse panbronchiolitis] Nihon Kyobu Shikkan Gakkai Zasshi 1987 Jun; 25(6): 632 - 42
 18. Izumi T. Diffuse panbronchiolitis. Chest 1991 Sep; 100(3): 596 - 7
 19. Kudoh S, Kimura H, Uetake K, et al. Clinical effects of low-dose long-term macrolides chemotherapy on diffuse panbronchiolitis [abstract]. The 24th meeting of the Japan Society of Chest Diseases. April 5-7, 1984, Tokyo. Nihon Kyobu Shikkan Gakkai Zasshi. 1984 Mar; 22 Suppl: 254
 20. Oda H, Kadota J, Kohno S, Hara K. Erythromycin inhibits neutrophil chemotaxis in bronchoalveoli of diffuse panbronchiolitis. Chest 1994 Oct;106(4): 1116 - 23
 21. Kitaichi M. Comparative pathology of inflammatory airways disease-A report made after the 1987 Milan congress. Sarcoidosis 1992;9: 625 - 8
 22. Desai SJ, Gephardt GN, Stoller JK. Diffuse panbronchiolitis preceding ulcerative colitis. Chest 1989 Jun; 95(6):1342 - 4
 23. Saito S, Mori M, Kawamura O, Umegai T, Kurosawa M, Kobayashi S. A case of allergic granulomatous angiitis (Churg-Strauss) associated with diffuse panbronchiolitis. Nippon Naika Gakkai Zasshi 1988 Mar;77(3): 445 - 6
 24. Okano A, Sato A, Suda T, Suda I, Yasuda K, Iwata M, Chida K. A case of diffuse panbronchiolitis complicated by malignant thymoma and Sjogren's syndrome. Nihon Kyobu Shikkan Gakkai Zasshi 1991 Feb; 29(2): 263 - 8
 25. Ono K, Shimamoto Y, Matsuzaki M, Sano M, Yamaguchi T, Kato O, Yamada H, Yamaguchi M. Diffuse panbronchiolitis as a pulmonary complication in patients with adult T-cell leukemia. Am J Hematol 1989 Feb;30(2): 86 - 90
 26. Mimura T, Yoshimura K, Nakamori Y, Nakata K, Tanimoto H. Non-Hodgkin lymphoma associated with diffuse panbronchiolitis. Nihon Kyobu Shikkan Gakkai Zasshi 1987 Nov; 25(11): 1211 - 8
 27. Macklem PT, Thurlbeck WM, Fraser RG. Chronic obstructive disease of small airways. Ann Intern Med 1971 Feb;74(2):167 - 7
 28. Gosink BB, Friedman PJ, Liebow AA. Bronchiolitis obliterans. Roentgenologic-pathologic

- correlation. *Am J Roentgenol Radium Ther Nucl Med* 1973 Apr;117(4): 816 - 32
29. Iwata M, Colby TV, Kitaichi M. Diffuse panbronchiolitis: diagnosis and distinction from various pulmonary diseases with centrilobular interstitial foam cell accumulations. *Hum Pathol* 1994 Apr; 25(4): 357 - 63
30. Nakata H, Kimoto T, Nakayama T, Kido M, Miyazaki N, Harada S. Diffuse peripheral lung disease: evaluation by high-resolution computed tomography. *Radiology* 1985 Oct; 157(1):181 - 5
31. Murata K, Itoh H, Todo G, Kanaoka M, Noma S, Itoh T, Furuta M, Asamoto H, Torizuka K. Centrilobular lesions of the lung: demonstration by high-resolution CT and pathologic correlation. *Radiology* 1986 Dec;161(3): 641 - 5
32. Akira M, Kitatani F, Lee YS, Kita N, Yamamoto S, Higashihara T, Morimoto S, Ikezoe J, Kozuka T. Diffuse panbronchiolitis: evaluation with high-resolution CT. *Radiology* 1988 Aug; 168(2): 433 - 8
33. Nishimura K, Kitaichi M, Izumi T, Itoh H. Diffuse panbronchiolitis: correlation of high-resolution CT and pathologic findings. *Radiology* 1992 Sep; 184(3): 779 - 85
34. Randhawa P, Hoagland MH, Yousem SA. Diffuse panbronchiolitis in North America. Report of three cases and review of the literature. *Am J Surg Pathol* 1991 Jan;15(1): 43 - 7
35. Kim JH, Jung KH, Han JH, Shim JJ, In KH, Kang KH, Yoo SH. Relation of epidermal growth factor receptor expression to mucus hypersecretion in diffuse panbronchiolitis. *Chest* 2004 Sep;126(3): 888 - 95